

BRIEF REPORT

Primary Meningococcal Arthritis

Marc I. Harwood, MD, Jason Womack, MD, and Rabul Kapur, MD

Meningitis and the clinical syndrome of acute meningococemia are well-described sequelae from infections caused by *Neisseria meningitidis*. Within the realm of this syndrome, secondary sites of infection are not uncommon. There is a concomitant septic arthritis in 11% of cases of meningococemia.¹ We describe below the rare clinical scenario of a 29-year-old woman with primary meningococcal arthritis without the clinical syndrome associated with meningococemia.

Case Report

A 29-year-old woman presented to the outpatient office with a chief complaint of an acutely painful and swollen left knee. On awaking that morning, she noted a decreased ability to flex and extend her left knee and extreme pain during ambulation. She had no medical or surgical history and was not on any medications. When doctors inquired about sexual contacts, she stated she had not been sexually active in the past 3 months. Three weeks before, she had a negative screening test for *Neisseria gonorrhoea* and *Chlamydia trachomatis* during an annual gynecologic examination. She was afebrile and other vital signs were normal. She appeared to be well, but an erythematous, warm, swollen left knee that was diffusely tender to palpation was found. Active and passive range of motion was severely limited secondary to pain. An erythematous, macular rash was noted on the bilateral lower extrem-

ities. She was promptly transferred to the hospital with the diagnosis of septic arthritis.

Orthopedic surgery consultation was obtained on arrival to the emergency department. Aspiration of the left knee yielded grossly purulent synovial fluid. It was sent for evaluation by Gram stain, culture, cell count, and crystal analysis. Serum laboratory testing for C-reactive protein, complete blood cell count, and 2 sets of blood cultures was performed (see Table 1). The patient was started on Vancomycin 1 g intravenously every 12 hours for Gram-positive bacteria, given the initial gram stain result. She was taken to the operating room for urgent arthroscopic incision, drainage, and lavage of the left knee. During transportation to the operating room, the patient developed pain in the left shoulder. Examination at that time revealed decreased range of motion secondary to pain. Arthrocentesis of the left shoulder, while the patient was under anesthesia, yielded grossly purulent fluid. Open incision and drainage of the left shoulder was performed, followed by arthroscopic incision and drainage of the left knee.

On postoperative day 1, blood cultures and synovial fluid cultures collected from operative intervention revealed Gram-negative diplococci. Ceftriaxone 1 g intravenously every 24 hours was initiated for presumed gonococcal arthritis. Soon thereafter, the organisms were identified as *Neisseria meningitidis*; vancomycin was discontinued. Two sets of blood cultures revealed *N. meningitidis*. The patient had fever of 102.9° F on postoperative day 2, but she remained stable and never showed signs or symptoms of meningitis or the clinical syndrome of meningococemia during her hospitalization. Physical and occupational therapy was initiated, with gradual improvement of the patient's range of motion of both her knee and shoulder. The macular rash on her extremities faded gradually throughout her hospital course. At discharge, a 14-day course of Ceftriaxone 1 g intravenously every 24 hours was completed. After a 1-week course of inpatient physical therapy, the patient began

This article was externally peer reviewed.

Submitted 21 August 2006; revised 14 July 2007; accepted 25 July 2007.

From the Department of Family and Community Medicine, Jefferson Medical College, Thomas Jefferson University, Philadelphia, PA (MIH); Department of Family Medicine, Robert Wood Johnson Medical School, University of Medicine and Dentistry of New Jersey, New Brunswick (JW); and Department of Family Medicine and Community Health, University of Pennsylvania, Philadelphia, PA (RK).

Funding: none.

Conflict of interest: none declared.

Corresponding author: Jason Womack, MD, Sports Medicine Fellow, Department of Family Medicine, UMDNJ-Robert Wood Johnson Medical School, MEB 2nd Floor, New Brunswick, NJ 08901 (E-mail: womackja@umdnj.edu).

Table 1. Initial Laboratory Data

Test	Results	Normal
Na	129 mEq/L	135–146 mEq/L
K	3.2 mEq/L	3.5–5.0 mEq/L
Cl	97 mEq/L	98–109 mEq/L
CO ₂	21 mEq/L	24–32 mEq/L
BUN mg/dL	12 mg/dL	7–21 mg/dL
Cr	1.5 mg/dL	0.7–1.4 mg/dL
Glucose	121 mg/dL	50–100 mg/dL
Ca	9 mg/dL	8.5–10.5 mg/dL
WBC	20.1 × 10 ³ /mm ³	4–11 × 10 ³ /mm ³
HGB	14 g/dL	12.5–15.0 g/dL
HCT	41.3%	36–46%
Plt	265 × 10 ³ /mL	140–400 × 10 ³ /mL
CRP	23.6 mg/L	0–8 mg/L
PT	15.8 sec	12.0–15.4 sec
PTT	35 sec	22–38 sec
ESR	31 mm/hr	0–20 mm/hr
Synovial Fluid		
Gram Stain	Gram + diplococci	
Crystals	None	
WBC	166,000	
Neutrophils	85%	
Lymphocytes	1%	
Monocytes	12%	

Na, sodium; K, potassium; Cl, chloride; CO₂, carbon dioxide; BUN, blood urea nitrogen; Cr, chromium; Ca, calcium; WBC, white blood cell; HGB, hemoglobin; HCT, hematocrit; Plt, platelet; CRP, C-reactive protein; PT, prothrombin time; PTT, partial thromboplastin time; ESR, erythrocyte sedimentation rate.

intense outpatient therapy. One month after discharge the patient regained full range of motion of her knee and shoulder without pain and was without any sequelae. Close contacts with the patient were treated with 1 dose of ciprofloxacin 500 mg by mouth.

Discussion

Bacterial arthritis has many causative organisms. *Staphylococcus aureus* is the most likely causative agent, occurring in 44% of cases.² Streptococcal and other Staphylococcal species are the next most likely organisms to cause septic arthritis.² Gram-negative enteric species, such as *Escherichia coli* and Pseudomonads, are much less common and affect neonates and people with immunodeficiencies. *N. gonorrhoea* is the most common cause in young adults.² Despite a 64% decline of all gonococcal disease from 1985 to 1997, emerging fluoroquino-

lone resistance may play a role in the re-emergence of this infection.³ It is associated with rash, migratory polyarthritides, and tenosynovitis. *Neisseria meningitidis* is a less common cause of septic arthritis, but its predilection for causing oligoarticular arthritis makes it difficult to separate it from disseminated gonococcal infection.⁴

Arthritic complications of meningococcal disease are common. Approximately 2% to 10% of cases of acute meningococcal infection are associated with some form of rheumatologic presentation.^{1,5} The pathogenesis of these manifestations occurs through a variety of mechanisms: direct hematogenous seeding of the synovium by circulating bacteria, causing a pyarthrosis; the formation of immune complexes, causing reactive arthritis; and hemarthrosis secondary to coagulopathy are 3 pathways for meningococcus to cause arthritic disease.^{1,5,6} A 1985 case report of 4 patients described these polyarthritic complications.⁵

Primary meningococcal arthritis (PMA) represents a rare form of meningococcal disease. Overall, rheumatic presentations of meningococcus are common, but primary meningococcal arthritis is rare outside of the clinical syndrome of acute meningococcemia or meningitis.¹ PMA is defined as acute septic arthritis without meningitis or the classical syndrome of meningococcemia (defined as the combination fever, rash, and hemodynamic instability).⁷ Giamerellis-Bourbolis et al⁸ reported 34 total cases of PMA in the literature from 1980 to 2002. The authors identified 3 additional cases in non-English language journals.^{9–11}

Septic arthritis is a medical emergency that needs prompt recognition and treatment to prevent local destruction of the joint and peripheral circulation of infection. Initial diagnosis of septic arthritis is often apparent. The patient will present with fever, rigors, and a warm, swollen, and painful joint.² The knee is the most common joint involved.¹² Further evaluation of septic arthritis includes arthrocentesis of the affected joint, complete blood cell count, and peripheral blood cultures. The synovial fluid should be cultured, Gram stained, and analyzed for cell count to help with initial management. The synovium is positive for meningococcus in 90% of PMA cases; the blood cultures are positive in 40% of cases.¹³ This information can help to differentiate bacteria that present similarly.

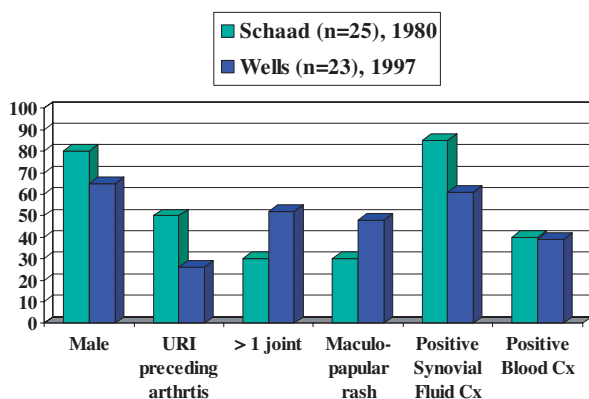

Figure 1. Comparison of signs and symptoms in 2 PMA case series.

The presentation of PMA can be very similar to that of other forms of septic arthritis, and can be identical to arthritic disease caused by gonococcus.^{4,14,15} Both bacteria have an affinity for causing an oligoarticular process associated with a rash. Direct bacterial invasion of the synovium via blood-borne infection is the proposed pathogenesis of PMA, with approximately 40% of patients having positive blood cultures.¹ Symptoms of an upper respiratory infection precede the arthritis in up to 50% of cases¹⁶; a maculopapular rash is another sign, noted in 30% of cases^{1,4} (see Figure 1^{1,6}). All the above were present in this patient. Primary meningococcal arthritis can be mistaken for any other form of septic arthritis, including disseminated gonococcal infection; therefore, isolation of the organism from the blood and synovium is essential to appropriately target treatment. A series of 4 case reports by Kidd⁵ in 1985 illustrates how PMA can be indistinguishable from gonococcus until final blood cultures are obtained.

Empiric antibiotic therapy is the first-line treatment of septic arthritis. Evaluation of synovial fluid Gram stain can help to guide initial therapy, but this often lacks sensitivity and specificity.² Gram-positive organisms cause the majority of septic arthritis, so it is appropriate to begin empiric coverage with an antistaphylococcal penicillin or first-generation cephalosporin. If gonococcus is suspected, a third-generation cephalosporin is the preferred first-line antimicrobial. A history of intravenous drug abuse or immunosuppression may suggest infection with Methicillin-resistant *S. aureus* or an opportunistic Gram-negative bacteria. In this scenario, vancomycin and/or broad Gram-neg-

ative coverage can be considered. Intravenous penicillin is the antibiotic of choice for PMA and other forms of meningococcal infection. In this patient, ceftriaxone was initiated for presumed gonococcal infection. Blood cultures revealed sensitivity to ceftriaxone, and it was continued at a dose of 1 g intravenously daily to complete a 14-day course. Antibiotic therapy should be targeted toward the offending organism when synovial cultures and/or blood cultures are available.

Removal of the infected synovial fluid from the joint cavity by either repeated daily arthrocentesis until effusion is no longer present or through aggressive open irrigation of the affected joint is the mainstay of therapy for septic arthritis after antibiotics.² This is done to prevent joint destruction and premature osteoarthritis that can be caused by the infection and associated inflammatory mediators.

Certain comorbidities place patients at particular risk for septic arthritis. Pre-existing joint disease is the foremost risk factor and is found in 47% of people who are diagnosed with septic arthritis.^{2,17} Other categories of risk include conditions causing a loss of skin integrity, such as psoriasis or injection drug abuse, and any condition associated with compromised immunity.²

In the realm of meningococcal infection, there are different serotypes that cause disease. Groups A, B, C, W135, Y, and Z are the 6 currently recognized forms of meningococcus. In the United States, the majority of infections are caused by groups B, C, and Y.¹⁸ The other serotypes each represent less than 5% of reported infections.^{18,19} Outbreaks have been associated with types B, C, and Y. A 2003 study of general meningococcal infections in France studied the pattern of different serotypes and the specific diseases they caused. The majority of infections were caused by types B and C. The other serotypes, W135 and Y, were much less common. Serotype Y was more likely to be found in immunosuppressed patients.²⁰ The clinical implications of serotyping may not be obviously apparent, but the introduction of the meningococcal conjugate vaccine may play an important role in the future of the disease. The vaccine is recommended for children 11 to 12 years old, unvaccinated adolescents entering high school, and previously unvaccinated college freshmen.²¹ It is currently formulated to cover serotypes A, C, Y, and W135; therefore, recipients are not protected from serotype B.²¹ Of note, our patient had never

received meningococcal vaccination and was found to be infected with serotype C.

Conclusion

Septic arthritis is a medical emergency that needs prompt evaluation and treatment. Primary meningococcal arthritis is a rare form of pyarthrosis caused by *N. meningitidis*, with relatively few cases found in the literature. It is very similar to, and can very easily be mistaken for, disseminated gonococcal disease. Evaluation of the synovium and blood cultures is critical to identifying the cause of septic arthritis. PMA should be considered in the differential diagnosis of any acute septic arthritis.

References

1. Schaad UB. Arthritis in disease due to *Neisseria meningitidis*. *Rev Infect Dis* 1980;2:880–8.
2. Ross JJ, Saltzman CL, Carling P, Shapiro DS. Pneumococcal septic arthritis: review of 190 cases. *Clin Infect Dis* 2003;36:319–27.
3. Centers for Disease Control and Prevention. Gonorrhea—United States, 1998. *MMWR Morb Mortal Wkly Rep* 2000;49:538–42.
4. Rompalo AM, Hook EW 3rd, Roberts PL, Ramsey PG, Handsfield HH, Holmes KK. The acute arthritis-dermatitis syndrome: the changing importance of *Neisseria gonorrhoeae* and *Neisseria meningitidis*. *Arch Intern Med* 1987;147:281–3.
5. Kidd BL, Hart HH, Grigor RR. Clinical features of meningococcal arthritis: a report of four cases. *Ann Rheum Dis* 1985;44:790–2.
6. Wells M, Gibbons R. Primary meningococcal arthritis: case report and review of literature. *Mil Med* 1997;162:769–72.
7. Kirsch EA, Barton RP, Kitchen L, Giroir BP. Pathophysiology, treatment and outcome of meningococemia: a review and recent experience. *Pediatr Infect Dis J* 1996;15:967–78; quiz 979.
8. Giamarellos-Bourboulis EJ, Grecka P, Petrikos GL, Toskas A, Katsilambros N. Primary meningococcal arthritis: case report and review. *Clin Exp Rheumatol* 2002;20:553–4.
9. Brawley RL, Barson WJ, Palmer R, Hilty MD, Koranyi K. Acute septic arthritis caused by *Neisseria meningitidis* serogroup W-135. *South Med J* 1980;73:395–6.
10. Cheng YK, Leo SW, Edwards CJ, Koh ET. Primary meningococcal arthritis and endogenous endophthalmitis: a case report. *Ann Acad Med Singapore* 2003;32:706–9.
11. De Laere E, Berghs B, Gordts B, Van Landuyt H. Primary meningococcal arthritis of the hip in an immunocompetent adolescent. *Acta Clin Belg* 2002;57:345–8.
12. Kandorp CJ, Dinant HJ, van de Laar MA, Moens HJ, Prins AP, Dijkman BA. Incidence and sources of native and prosthetic joint infection: a community based prospective survey. *Ann Rheum Dis* 1997;56:470–5.
13. Ortiz-Santamaria V, Gimenez M, Casado E, Olive A. Primary meningococcal arthritis in the elderly. *Clin Rheumatol* 2001;20:159.
14. Pinals RS, Ropes MW. Meningococcal arthritis. *Arthritis Rheum* 1964;7:241–58.
15. Fernando NK, Gupta YK, Kothari NK, Weinstein MP. Purulent meningococcal arthritis in an adult. *J Med Soc NJ* 1980;77:590–1.
16. Byeff PD, Suskiewicz L. Meningococcal arthritis. *JAMA* 1976;235:2752.
17. Vikram HR, Buencamino RB, Aronin SI. Primary meningococcal arthritis in a prosthetic knee joint. *J Infect* 2001;42:279–81.
18. Rosenstein NE, Perkins BA, Stephens DS, et al. The changing epidemiology of meningococcal disease in the United States, 1992–1996. *J Infect Dis* 1999;180:1894–901.
19. Prevention and control of meningococcal disease. Recommendations of the Advisory Committee on Immunization Practices (ACIP). *MMWR Recomm Rep* 2000;49(RR-7):1–10.
20. Vienne P, Ducos-Galand M, Guiyoule A, et al. The role of particular strains of *Neisseria meningitidis* in meningococcal arthritis, pericarditis, and pneumonia. *Clin Infect Dis* 2003;37:1639–42.
21. Bilukha OO, Rosenstein N, National Center for Infectious Diseases, Centers for Disease Control and Prevention (CDC). Prevention and control of meningococcal disease. Recommendations of the Advisory Committee on Immunization Practices (ACIP). *MMWR Recomm Rep* 2005;54(RR-7):1–21.