

## BRIEF REPORT

## Spontaneous Peripartum Coronary Artery Dissection Presentation and Outcome

George L. Higgins, III, MD, Jennifer S. Borofsky, MD, Christine B. Irish, MD, Thomas S. Cochran, MD, and Tania D. Strout, PhD, RN, MS

**Objective:** The objective of this study was to determine whether spontaneous peripartum coronary artery dissection (SPCAD) is a cause of acute myocardial infarction in women.

**Methods:** Patients with SPCAD reported in the recent literature were analyzed to elucidate the clinically relevant characteristics of this condition.

**Results:** Forty-seven cases of SPCAD are described. Patient characteristics include the following: mean age,  $33.5 \pm 5.2$  years; gravity, 2.7 (95% confidence interval, 1.8–3.5); mean gestational age if prepartum,  $32.5 \pm 4.2$  weeks (range, 23–36 weeks); and mean onset if postpartum,  $22.9 \pm 26.1$  days (range, 3–90 days). Only 17 patients (36%) reported a cardiac risk factor, with the most frequent being smoking. All presented with characteristic ischemic pain; 25% of patients were hemodynamically unstable; and 81% of initial electrocardiograms demonstrated ST-elevation myocardial infarctions. The left coronary artery system was involved 81% of the time. Thirty percent of patients were managed conservatively or with thrombolytic therapy, whereas 34% received emergent percutaneous cardiac intervention and 36% required bypass surgery. There were no maternal deaths. Long-term follow-up revealed good cardiac function in the majority of patients, although 3 women required heart transplantation.

**Conclusions:** SPCAD can occur weeks before or after delivery and should be considered in women presenting during the peripartum period with acute chest pain. (J Am Board Fam Med 2013;26:82–89.)

**Keywords:** Peripartum Coronary Artery Dissection, Spontaneous Coronary Artery Dissection

Spontaneous peripartum coronary artery dissection (SPCAD) is a rare but devastating complication of term pregnancy in women. The majority of the victims are young, have few if any cardiac risk factors, and can dissect days to weeks before or after delivery. They typically incur large myocardial infarctions and present significant challenges to diagnosis and management.

### Goals of This Investigation

We recently encountered such a patient and describe her case in detail. In addition, we reviewed the current medical literature relating to this condition and report the general characteristics of this patient population, including presenting signs and symptoms, diagnostic clues, management options, and outcomes.

### Case Report

A 25-year old woman presented to the emergency department (ED) with a complaint of pleuritic chest pain. Five days earlier she underwent an uncomplicated cesarean delivery performed at 40 weeks' gestation after attempted elective induction resulted in fetal distress. Her inpatient hospital course was uneventful. After discharge she experienced several brief episodes of sharp chest pain, which were described as mild and transient and resolved spontaneously. On the day of presentation she was breastfeeding her infant when her chest pain recurred and persisted. Initially mild, it be-

This article was externally peer reviewed.

Submitted 22 January 2012; revised 12 June 2012; accepted 19 June 2012.

From the Department of Emergency Medicine, Maine Medical Center, Portland (GLH, CBI, TSC, TDS); and the Department of Internal Medicine, University of Vermont, Burlington (JSB).

Funding: none.

Prior presentation: This work was presented at the 2010 American College of Emergency Physicians Research Forum, Las Vegas, Nevada (September 28–29, 2010).

Conflict of interest: none declared.

Corresponding author: George L. Higgins, III, MD, Director of Research, Maine Medical Center, Department of Emergency Medicine, 47 Bramhall Street, Portland, ME 04102 (E-mail: [higgig@mmc.org](mailto:higgig@mmc.org)).

**Figure 1. Prehospital electrocardiogram (ECG) demonstrating atrial fibrillation and acute lateral ST-elevation myocardial infarction with reciprocal changes in the inferior leads.**

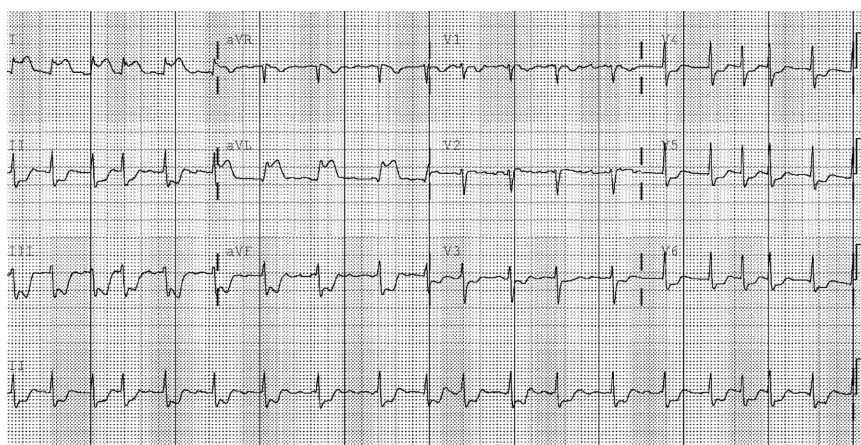

came progressively more severe over the course of several hours, with radiation to her back and left shoulder. In addition, she reported worsening shortness of breath and that deep breaths exacerbated her pain. Her symptoms prompted family members to call their local emergency medical services unit for assistance.

The patient arrived via ambulance, having received morphine and aspirin during transport, and immediately was placed in a critical care bay because of severe respiratory distress. She appeared anxious, pale, and diaphoretic and complained of sharp chest pain that was worse with inspiration. During direct questioning, she denied the presence of fever, chills, lightheadedness, cough, hemoptysis, or calf swelling. She had a history of polycystic ovarian syndrome but no history of deep vein thrombosis or pulmonary embolism. She had no known cardiac risk factors. She was not taking any prescribed medications and denied any current or previous drug abuse, including cocaine. She was a nonsmoker.

In addition to a heart rate of 100 beats per minute and a blood pressure of 126/84 mm Hg, her initial vital signs were notable for an irregularly irregular tachycardia and an oxygen saturation of 90% on room air, which was significantly different from the initial prehospital oxygen saturation of 100%, a value obtained approximately 20 minutes earlier at the patient's home. Lung auscultation demonstrated diffuse crackles bilaterally. Heart auscultation revealed an irregular rhythm without murmur or rub. Lower extremity examination was normal without calf tenderness or asymmetry. The

remainder of her physical examination was unrevealing.

Review of the prehospital 12-lead electrocardiogram (ECG) demonstrated a sinus rhythm with ST elevation in lead I and L, and ST depression in leads II, III and F. These dynamic changes were confirmed with the initial ECG performed in the ED. In addition, her rhythm now demonstrated atrial fibrillation (Figure 1). Serial ECGs performed during her care in the ED exhibited progression of the ST elevation to include leads V1 and V2, consistent with an evolving anterolateral acute myocardial infarction (AMI), and her atrial fibrillation spontaneously converted to a sinus rhythm (Figure 2).

Given her rapidly deteriorating condition, the patient was intubated quickly for impending hypoxic respiratory failure. Her chest radiograph demonstrated diffuse alveolar opacities bilaterally, consistent with pulmonary edema. A computed tomography scan of the chest was performed immediately to search for thoracic aortic dissection and pulmonary embolus; the interventional team was notified simultaneously of the need for emergent cardiac catheterization. The patient's thoracic computed tomography scan demonstrated only interstitial edema.

The cause of this young and otherwise healthy woman's acute coronary syndrome was suspected to be spontaneous peripartum coronary artery dissection, and she was transferred emergently to the interventional suite for percutaneous cardiac intervention. Catheterization revealed an extensive dissection involving the left main, left anterior de-

**Figure 2. Emergency Department electrocardiogram (ECG) demonstrating return of regular sinus rhythm and evolving antero-apical ST-elevation myocardial infarction.**

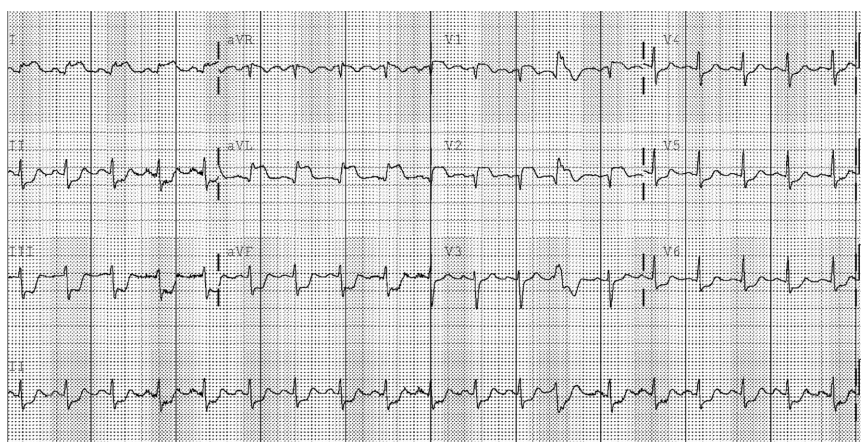

scending, and diagonal coronary arteries (Figure 3). The patient ultimately required surgical revascularization and the placement of a left ventricular assist device. She survived her acute event and subsequently has undergone successful heart transplantation. She now has resumed a relatively normal life with essentially no restrictions.

## Methods

A comprehensive MEDLINE search was conducted, identifying published case reports and case series of pregnancy-related spontaneous coronary

**Figure 3. Emergent cardiac catheterization angiogram demonstrating no flow through the left main, left anterior descending and diagonal coronary arteries.**

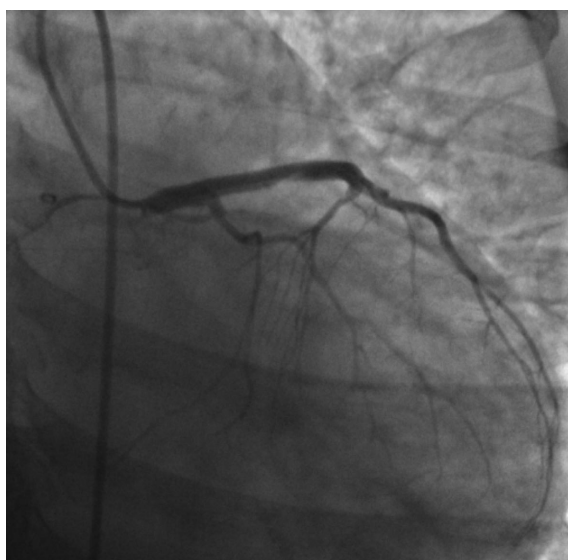

artery dissection. The search was performed using the terms *coronary artery dissection* or *spontaneous coronary artery dissection* and either *pregnancy* or *postpartum* for articles published between 1996 and the time of the search (July 2009). Only reports published during this time frame were included to minimize variation from current management. All reports of SPCAD occurring during pregnancy or within 90 days of abortion or delivery were included. Using a standardized data extraction tool, the following elements were collected by a single investigator: age, pregnancy and delivery-related complications, timing of SPCAD, cardiovascular risk factors, presenting symptoms, ECG findings, culprit vessels, interventions, and follow-up cardiac function.

Data were entered into a Microsoft Excel (Microsoft Corp., Redmond, WA) spreadsheet program for cleaning and analysis. Descriptive statistics were used to characterize the study population. Summated data are presented as numbers and percentages. Maine Medical Center's institutional review board designated exempted status to this investigation.

## Results

Forty-six published cases of SPCAD were identified.<sup>1-44</sup> In addition to our sentinel case, these comprise the 47 cases of SPCAD described in this report. Not all data elements were reported in every instance.

Patient demographics, timing of SPCAD, and cardiac risk factors are displayed in Table 1. The

**Table 1. Patient Age, Cardiac Risk Factors, and Timing of Dissection**

Case	Age (years)	Timing of SPCAD	Cardiac Risk Factors
1	38	28 days postpartum	None
2	26	34 weeks gestation	None
3	34	7 days postpartum	None
4	31	8 days postpartum	None
5	30	5 days postpartum	HL
6	26	90 days postpartum	None
7	52	10 days postpartum	None
8	37	21 days postpartum	None
9	26	14 days postpartum	Smoker
10	33	10 days postpartum	NR
11	34	34 weeks gestation	HTN, smoker
12	41	8 days postpartum	None
13	32	34 weeks gestation	FH, HTN, smoker
14	32	63 days postpartum	FH
15	35	11 days postpartum	Smoker
16	34	35 days postpartum	None
17	34	7 days postpartum	None
18	34	32 weeks gestation	None
19	36	36 weeks gestation	None
20	31	30 days postpartum	NR
21	29	4 days postpartum	None
22	38	14 days postpartum	None
23	34	84 days postpartum	None
24	31	3 days postpartum	None
25	37	8 days postpartum	FH
26	23	60 days postpartum	Smoker
27	38	34 weeks gestation	FH, HL
28	39	7 days postpartum	None
29	22	10 days postpartum	Smoker, HL
30	36	34 weeks gestation	None
31	37	60 days postpartum	None
32	33	26 weeks gestation	Smoker
33	33	26 weeks gestation	NR
34	31	8 days postpartum	None
35	35	14 days postpartum	HTN
36	32	3 days postpartum	None
37	37	days postpartum	None
38	24	35 weeks gestation	None
39	36	28 days postpartum	FH
40	34	5 days postpartum	Smoker
41	NR	36 weeks gestation	None
42	40	7 days postpartum	None
43	32	7 days postpartum	HTN
44	37	4 days postpartum	Smoker
45	29	23 weeks gestation	None
46	34	84 days postpartum	FH
47	25	5 days postpartum	None

FH, family history; HL, hyperlipidemia; HTN, hypertension; NR, not reported; SPCAD, spontaneous peripartum coronary artery dissection.

mean age of these women was  $33.5 \pm 5.2$  years [95% confidence interval [CI], 31.9–35). The majority reported having previous uneventful pregnancies (mean gravity, 2.7 [95% CI, 1.8–3.5]).

The presence or absence of cardiac risk factors was documented in 44 cases. Seventeen patients (39%) reported at least one cardiovascular risk factor, with the most frequent being smoking history (23%), family history (16%), hypertension (9%), and lipid disorder (7%). However, only 4 women (9%) had more than one risk factor, whereas 27 (61%) reported no known risk factors. No case reported associated illicit substance use such as cocaine.

Thirty-five women (74%) developed SPCAD during the postpartum period, with a mean interval of  $22.9 \pm 26.1$  days (range, 3–90 days) after delivery. Two of these women experienced SPCAD after aborted pregnancies. For those women developing SPCAD during pregnancy, the mean gestational age was  $32.5 \pm 4.2$  weeks (range, 23–36 weeks).

Patient presenting symptoms, initial ECG changes, identification of the culprit vessel(s), and therapeutic interventions are displayed in Table 2. All patients presented shortly after experiencing chest pain, which was described uniformly with classic ischemic modifiers suggestive of acute coronary syndrome. Associated symptoms and signs were reported in 44 cases and most frequently included dyspnea (34% of patients) and diaphoresis (30% of patients). Seven women (16%) had experienced previous self-limited chest pain.

Ten women (25%) were hemodynamically unstable at the time of presentation; this was defined as hypotension, bradycardia, reported cardiogenic shock, or ventricular fibrillation. Six patients (14%) received advanced cardiac life support interventions and 12 (26%) required emergent intra-aortic balloon pump support.

All women experienced AMI as a result of their SPCAD. Specific initial ECG findings were reported in 42 cases. Of these, 34 (81%) demonstrated ST-elevation myocardial infarctions. Cardiac catheterization, intravenous ultrasound, multidetector computerized tomography, or a combination of these modalities was used to identify the culprit vessel(s). The left coronary artery system (left main, left anterior descending, left circumflex, or a combination of these vessels) was involved 81% of the time (38 cases), whereas the right coronary artery was the

**Table 2. Patient Complaints, Electrocardiogram (ECG) Changes, Culprit Vessel(s), and Treatment**

Case	Presenting Complaint/Status	Type of AMI	Culprit Vessel(s)	Treatment
1	Chest pain	STEMI	LAD, LCX	IABP, PCI (×2)
2	Chest pain	STEMI	Left main	IABP, CABG
3	Chest pain	STEMI	LAD	PCI (×2)
4	Chest pain	NSTEMI	RCA	PCI
5	Chest pain, HDI	STEMI	LAD	Lytics, IABP, PCI, transplant
6	Chest pain	STEMI	LAD	Medical
7	Chest pain	STEMI	Left main, LAD, RCA, LCX	IABP, CABG
8	Chest pain	STEMI	LCX	Medical
9	Chest pain, SOB	NSTEMI	LAD	CABG
10	Chest pain, diaphoresis	STEMI	RCA	PCI
11	Chest pain, diaphoresis, SOB	STEMI	Left main, LAD, LCX	CABG
12	Chest pain	STEMI	Distal branches	Medical
13	Chest pain, diaphoresis, SOB, SLCP	NSTEMI	LAD	Medical
14	Chest pain	NSTEMI	LAD, LCX	PCI
15	Chest pain, SLCP	STEMI	LAD	Medical
16	Chest pain, SLCP	STEMI	Left main, LAD	Medical
17	Chest pain	NSTEMI	LAD	Medical
18	Chest pain, SOB, HDI	STEMI	RCA	PCI (×2)
19	Chest pain, HDI	STEMI	LAD	IABP, CABG
20	Chest pain	STEMI	Left main	Lytics, IABP, CABG, transplant
21	Chest pain, SOB, HDI	STEMI	Left main, LAD, LCX	IABP, CABG
22	Chest pain, diaphoresis	AMI	Left main, LAD	CABG
23	Chest pain, diaphoresis, SOB	STEMI	Left main	IABP, CABG
24	Not reported	AMI	Left main, LAD	PCI
25	Chest pain, diaphoresis, SOB	STEMI	Left main, LAD	CABG
26	Chest pain, diaphoresis, SOB, HDI	STEMI	Left main, LAD, LCX	IABP, PCI
27	Chest pain, SOB	STEMI	LAD	Medical
28	Chest pain, diaphoresis, SOB	NSTEMI	LAD, RCA, LCX	Medical
29	Chest pain	NSTEMI	LAD	Medical
30	Chest pain, diaphoresis, HDI	STEMI	RCA	PCI
31	Chest pain, SLCP	STEMI	LAD	Medical, lytics
32	Chest pain	NSTEMI	Left main	IABP, CABG
33	Chest pain, SLCP, HDI	STEMI	Left main, LAD, LCX	IABP, CABG
34	Chest pain	STEMI	LAD	Medical
35	Chest pain, diaphoresis, SOB	STEMI	LAD	Lytics, IABP, PCI
36	Chest pain, SOB	STEMI	Left main	CABG
37	Not reported	AMI	LAD	Lytics, PCI
38	Chest pain	AMI	LAD	Medical
39	Chest pain, diaphoresis, SOB	STEMI	LAD	Medical
40	Chest pain	STEMI	LAD	PCI
41	Chest pain, diaphoresis, SOB, HDI	STEMI	RCA	PCI
42	Chest pain, diaphoresis, HDI	STEMI	LAD	PCI
43	Chest pain, SOB, HDI	STEMI	Left main	IABP, CABG
44	Chest pain	AMI	LAD, LCX	PCI, CABG
45	Chest pain	STEMI	LAD, RCA	PCI
46	Chest pain, SLCP	STEMI	Left main, LAD	IABP, CABG
47	Chest pain, HDI, SOB	STEMI	Left main, LAD	IABP, CABG, LVAD, transplant

AMI, acute myocardial infarction (ST segment changes not specified); CABG, coronary artery bypass graft; HDI, hemodynamic instability; IABP, intra-aortic balloon pump; LAD, left anterior descending; LVAD, left ventricular assist device; LCX, left circumflex; NSTEMI, non-ST elevation myocardial infarction; PCI, percutaneous intervention; RCA, right coronary artery; SOB, shortness of breath; SLCP, self-limited chest pain; STEMI, ST elevation myocardial infarction.

culprit vessel in 5 cases (11%). Both left and right coronary artery systems were involved in 3 cases (6%); in one instance the dissection was described as involving only “small branches.”

It is not surprising that the reported treatment strategies used in this cohort of young women with acute coronary syndrome favored procedural over pharmacological interventions. Seventeen women (36%) underwent emergent coronary artery bypass grafting, 16 (34%) received emergent percutaneous intervention, and 14 patients (30%) were managed with either conservative medical or thrombolytic therapy.

Patient outcome data were reported based on patient condition at discharge or at various follow-up appointments. Numerous outcome measures were described, making it difficult to compare cases or identify trends. However, no cases of maternal death were reported, although fetal demise was directly attributed to intrapartum SPCAD in 3 instances (6%). Long-term follow-up, when described, revealed good cardiac function in the majority of patients. Three women eventually underwent successful heart transplantation.

## Discussion

Patients younger than age 45 years account for approximately 10% of AMIs in the United States. The majority of this subpopulation are men with known cardiac risk factors and occult atherosclerotic coronary artery disease.<sup>1</sup> It is fortunate that peripartum AMI is an uncommon event. A recent US population-based report estimated the incidence of AMI to be 1 in every 16,129 pregnancies, with a mortality rate of approximately 5%.<sup>45</sup> Although most of these women are documented to have typical atherosclerotic obstructive coronary artery disease as the cause of their AMI, up to 1 in 4 will prove to have SPCAD.<sup>46</sup> The initial diagnostic approach to these young, pregnant women with suspected acute coronary syndrome obviously will be the same, with most undergoing emergent diagnostic coronary artery catheterization, which should differentiate atherosclerotic disease from dissection. However, it is prudent to remember that the ideal management of these patients differs, as described below, and it is important to keep SPCAD on the list of differential diagnoses when dealing with this specific subpopulation of patients.

The incidence of spontaneous coronary artery dissection for the general population with AMI is

estimated to be less than 1%.<sup>47</sup> However, approximately 25% of pregnant women who experience AMI are found to have SPCAD as the cause, suggesting that hormonal and physiologic factors associated with pregnancy likely play a contributing role. Postulated pathophysiological mechanisms include pregnancy; labor- and delivery-induced increases in cardiac output and arterial shear forces; alterations in collagen synthesis; increased progesterone and estrogen levels; and alterations in the coagulation and fibrinolysis systems, resulting in a prothrombotic state.<sup>4,7,46</sup> The end result is a coronary artery hemorrhagic dissection, with or without an intimal tear, that usually begins within 2 cm of the aortic ostium, extends distally, and compresses the true lumen.

Before the widespread and immediate availability of advanced cardiac services, short-term patient mortality from SPCAD approached 40%.<sup>4</sup> It is reassuring that our review of all cases reported during the era of more advanced therapeutic cardiac options failed to identify a single case of maternal mortality. It is possible, however, that publication bias may be contributing to these impressive outcomes.

Our analysis indicates that women with SPCAD can present weeks before delivery (a mean gestational age of 32.5 weeks, with a lower-end range of 23 weeks) or after delivery (a mean of 30 days postpartum, with an upper-end range of 90 days). Therefore, we suggest asking women of childbearing age who present with signs and symptoms suggestive of acute coronary syndrome about their recent obstetric history. In addition, we found that these women are less likely to have predisposing cardiac risk factors and usually present relatively soon after the onset of classic symptoms of ischemic pain. Acute dyspnea and diaphoresis often are experienced as well. One of 4 women will be hemodynamically unstable at the time of arrival at the ED.

The majority of patients with SPCAD will demonstrate electrocardiographic evidence of an ST-segment elevation myocardial infarction, most often in a left coronary artery system distribution. This reflects that more than 80% of these dissections involve the left coronary artery and its major divisions. For the pregnant woman undergoing emergent diagnostic cardiac catheterization, all possible measures should be implemented to protect the fetus from harmful exposure to radiation.

Historically, some women with SPCAD survived with relatively good functional outcomes us-

ing medical therapy alone. Most received intravenous heparin without anecdotal reports of adverse effects. However, there also is anecdotal and theoretical evidence to suggest that thrombolytics may potentiate the hemorrhagic dissection.<sup>48,49</sup> In addition, thrombolytics are relatively contraindicated during pregnancy (class C, with no reliable studies reported).<sup>7</sup> It is important to weigh the potential benefits of thrombolytic therapy with the risks of harm in every specific circumstance. It has been recommended that thrombolytics should be avoided for at least 2 weeks after delivery of the fetus.<sup>22</sup>

The currently preferred management option for SPCAD is percutaneous coronary intervention if the dissection is anatomically amenable to stenting. However, given the nature of these lesions, coronary artery bypass graft surgery is often required. Finally, it should be emphasized that women with prepartum SPCAD should be managed by a multidisciplinary team, including an obstetric consultant.<sup>12</sup> These women seem to have a high likelihood of surviving their event with near-normal long-term cardiac function.

A potential limitation of this review should be mentioned. There is the possibility of publication bias, with cases demonstrating favorable clinical outcomes being preferentially submitted for consideration. However, reviewing the medical literature (mainly case reports) before our cutoff of 1996 suggests that the maternal and fetal mortality from this condition was not insignificant. Therefore, the impressively favorable outcomes observed in our review (no reported maternal mortality) might well represent the impact of recent advances in the overall care of patients experiencing acute coronary syndromes coupled with the general health of this selected patient population.

## Conclusion

It is important for clinicians to consider SPCAD in women of childbearing age who present with signs and symptoms consistent with an acute coronary syndrome. Obtaining a recent obstetric history will identify the possibility of this condition. SPCAD can mimic other more common pregnancy-related conditions such as pulmonary embolism, resulting in a delay in diagnosis and definitive management.

## References

1. Choudry L, Marsh JD. Myocardial infarction in young patients. *Am J Med* 1999;107:254–61.
2. Maeder M, Ammann P, Angehrn W, et al. Idiopathic spontaneous coronary artery dissection: incidence, diagnosis and treatment. *Int J Cardiol* 2005;101:363–9.
3. Roig S, Gomez JA, Fiol M, et al. Spontaneous coronary artery dissection causing acute coronary syndrome: an early diagnosis implies a good prognosis. *Am J Emerg Med* 2003;21:549–51.
4. Koul AK, Hollander G, Moskovits N, et al. Coronary artery dissection during pregnancy and the postpartum period: two case reports and review of literature. *Catheter Cardiovasc Interv* 2001;52:88–94.
5. Azzarelli S, Fiscella D, Amico F, et al. Multivessel spontaneous coronary artery dissection in a postpartum woman treated with multiple drug-eluting stents. *J Cardiovasc Med (Hagerstown)* 2009;10:340–3.
6. Rahman S, Abdul-Waheed M, Helmy T, et al. Spontaneous left main coronary artery dissection complicated by pseudoaneurysm formation in pregnancy: role of CT coronary angiography. *J Cardiothorac Surg* 2009;4:15.
7. Appleby CE, Barolet A, Ing D, et al. Contemporary management of pregnancy-related coronary artery dissection: a single-centre experience and literature review. *Exp Clin Cardiol* 2009;14:e8–16.
8. Bilgehan K, Roffi M. Postpartal dissection of all coronary arteries in an in vitro-fertilized postmenopausal woman. *Texas Heart Inst J* 2009;36:168–70.
9. Van den Branden BJL, Bruggeling WAJ, Corbeij HMA, et al. Spontaneous coronary artery dissection in the postpartum period. *Neth Heart J* 2008;16:412–4.
10. Patel KP, Sotolongo RP, Myrick TW. Off-pump coronary artery bypass grafting for spontaneous coronary artery dissection in a 26-year-old patient two weeks post-partum: a case report and review. *J Extra Corpor Technol* 2008;40:127–9.
11. Iltumur K, Karahan Z, Ozmen S, Danis R, Toprak N. Spontaneous coronary artery dissection during hemodialysis in the post-abortion period. *Int J Cardiol* 2008;127:e45–7.
12. Sherif HMF, Nguyen HC, Sarter BH, et al. Spontaneous coronary artery dissection in later pregnancy: a multidisciplinary approach to management. *Ann Thorac Surg* 2008;85:1793–4.
13. Collyer M, Bellenger N, Nachimuthu P, Parasuraman R, Taylor MJ. Postpartum coronary artery dissection. *J Obstet Gynaecol* 2008;28:451–3.
14. Shahabi S, Smith NA, Chanana C, et al. Pregnancy-associated myocardial infarction: a report of two cases and review of the literature. *Upsala J Med Sci* 2008;113:325–30.
15. Kalra N, Greenblatt J, Ahmed S. Postpartum spontaneous coronary artery dissection (SCAD) managed conservatively. *Int J Cardiol* 2008;129:e53–5.
16. Satoda M, Takagi K, Uesugi M, et al. Acute myocardial infarction caused by spontaneous postpartum

- coronary artery dissection. *Nat Clin Pract Cardiovasc Med* 2007;4:688–92.
17. Kiernan TJ, Rochford M. Postpartum spontaneous coronary artery dissection: an important clinical link with anticardiolipin antibody. *Int J Cardiol* 2007;114:e75–6.
  18. Schiff JH, Gries A, Ehehalt R, et al. A pregnant woman with acute myocardial infarction due to coronary artery dissection: pre-hospital and in-hospital management. *Resuscitation* 2007;73:467–74.
  19. Aliyary S, Mariani MA, Verhorst PMJ, et al. Staged therapeutic approach in spontaneous coronary artery dissection. *Ann Thorac Surg* 2007;83:1879–81.
  20. Paez M, Buisan F, Herrero E. Spontaneous dissection of the left coronary artery trunk during the postpartum period treated with revascularization surgery, ventricular assistance, and a successful heart transplant. *Acta Anaesthesiol Scand* 2007;51:960–1.
  21. Goland S, Schwarz ER, Siegel RJ, et al. Pregnancy-associated spontaneous coronary artery dissection. *Am J Obstet Gynecol* 2007;197:e11–3.
  22. Frey BW, Grant RJ. Pregnancy-associated coronary artery dissection: a case report. *J Emerg Med* 2006;30:307–10.
  23. Gasparovic H, Ugljen R, Coric V, et al. Surgical treatment of postpartal spontaneous left main coronary artery dissection. *Thorac Cardiovasc Surg* 2006;54:70–1.
  24. Chabrot P, Motreff P, Boyer L. Postpartum spontaneous coronary artery dissection: a case of pseudoaneurysm evolution detected on MDCT. *AJR Am J Roentgenol* 2006;187:W660.
  25. Rogers IS, Rinaldi MJ, Humphrey CB, et al. Postpartum dissection of the left main coronary artery. *Clin Cardiol* 2006;29:175–8.
  26. Luceri S, Paolillo V, De Benedictis M, et al. Spontaneous dissection of the left coronary tree after an interruption of pregnancy treated with extensive stenting. *J Invasive Cardiol* 2006;18:117–20.
  27. Phillips LM, Makaryus AN, Beldner S, Spatz A, Smith-Levitin M, Marchant D. Coronary artery dissection during pregnancy treated with medical therapy. *Cardiol Rev* 2006;14:155–7.
  28. Schroder C, Stoler RC, Branning, Choi JW. Postpartum multivessel spontaneous coronary artery dissection confirmed by coronary CT angiography. *Proc (Bayl Univ Med Cent)* 2006;19:338–41.
  29. Nallamothu BK, Saint M, Saint S, Mukherjee D. Double jeopardy. *N Engl J Med* 2005;353:75–80.
  30. Terrovitis JV, Kanakakis J, Nanas JN. Spontaneous coronary artery dissection as a cause of acute myocardial infarction in the postpartum period. *Cardiol Rev* 2005;13:211–3.
  31. Shah P, Dzavik V, Cusimano RJ, et al. Spontaneous coronary artery dissection of the left main coronary artery. *Can J Cardiol* 2004;20:815–8.
  32. Tang ATM, Cusimano RJ. Spontaneous coronary artery dissection complicating midterm pregnancy. *Ann Thorac Surg* 2004;78:e35.
  33. Krishnamurthy M, Desai R, Patel H. Spontaneous coronary artery dissection in the postpartum period: association with antiphospholipid antibody syndrome. *Heart* 2004;90:e53.
  34. Juszczak M, Marnejon T, Hoffman DA. Spontaneous coronary artery dissection postpartum. *J Invasive Cardiol* 2004;9:524–6.
  35. Jaigobin C, Silver F. Stroke secondary to postpartum coronary artery dissection. *Can J Neurol Sci* 2003;30:168–70.
  36. Esinler I, Yigit N, Ayhan A, et al. Coronary artery dissection during pregnancy. *Acta Obstet Gynecol Scand* 2003;82:194–6.
  37. Dhawan R, Singh G, Fesniak H. Spontaneous coronary artery dissection: the clinical spectrum. *Angiology* 2002;54:89.
  38. Kamineni R, Sadhu A, Alpert JS. Spontaneous coronary artery dissection: report of two cases and a 50-year review of the literature. *Cardiol Rev* 2002;10:279–84.
  39. McKechnie RS, Patel D, Eitzman DT, et al. Spontaneous coronary artery dissection in a pregnant woman. *Obstet Gynecol* 2001;98:899–902.
  40. Lerakis S, Manoukian S, Martin RP. Transesophageal echo detection of postpartum coronary artery dissection. *J Am Soc Echocardiogr* 2001;14:1132–3.
  41. Eby CS, McBride LR. Postpartum coronary artery dissection complicated by heparin-induced thrombocytopenia and thrombosis. *Ann Thorac Surg* 2001;71:1025–7.
  42. Lane JE, Cartledge RG, Johnson JH. Successful surgical treatment of spontaneous coronary artery dissection. *Curr Surg* 2001;58:316–8.
  43. Togni M, Amann FW, Follath F. Spontaneous multivessel coronary artery dissection in a pregnant woman treated successfully with stent implantation. *Am J Med* 1999;107:407–8.
  44. Vilke GM, Mahoney G, Chan TC. Postpartum coronary artery dissection. *Ann Emerg Med* 1998;32:260–2.
  45. James AH, Jamison MG, Biswas MS, Brancazio LR, Swamy GK, Myers ER. Acute myocardial infarction in pregnancy: a United States population-based study. *Circulation* 2006;113:1564–71.
  46. Roth A, Elkayam U. Acute myocardial infarction associated with pregnancy. *J Am Coll Cardiol* 2008;52:171–80.
  47. Nishikawa H, Nakanishi S, Nishiyama S, et al. Primary coronary artery dissection: its incidence, mode of onset and prognostic evaluation. *J Cardiol Suppl* 1988;18:307–17.
  48. Zupan I, Noc M, Trinkaus D, et al. Double vessel extension of spontaneous left main coronary artery dissection in young women treated with thrombolysis. *Catheter Cardiovasc Interv* 2001;52:226–30.
  49. Buys EM, Suttrop MJ, Morshuis WJ, et al. Extension of spontaneous coronary artery dissection due to thrombolytic therapy. *Cathet Cardiovasc Diagn* 1994;33:157–60.